#### **POST SURGICAL WOUND**

Wound after flap reconstruction

(excision of melanoma)

**Location: Right knee** 

**Female** 

Age: 56 Years

**Start Q.Light®: 21/06/2006** 

Full Closure: 14/08/2006

**Total Treatment Time: 7 weeks** 

**Treatment: 10 minutes daily** 

#### Non Healing Wound after Excision of Melanoma

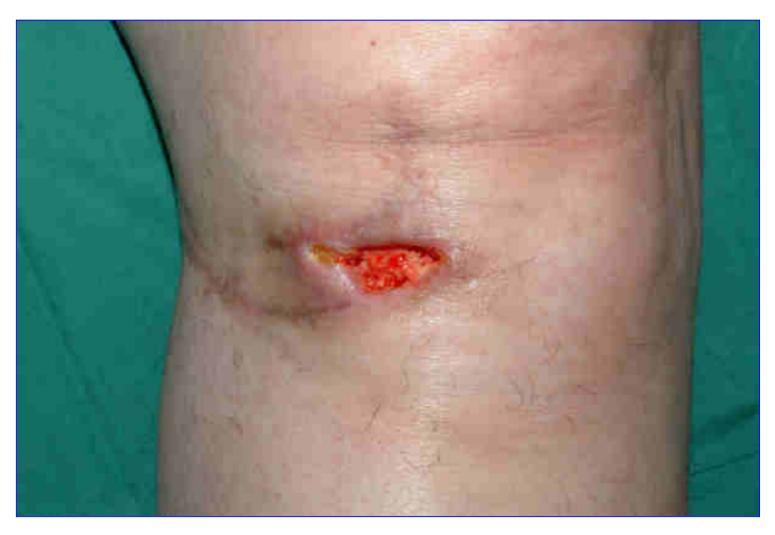

**Dept of Plastic & Reconstructive Surgery / UZGent** 



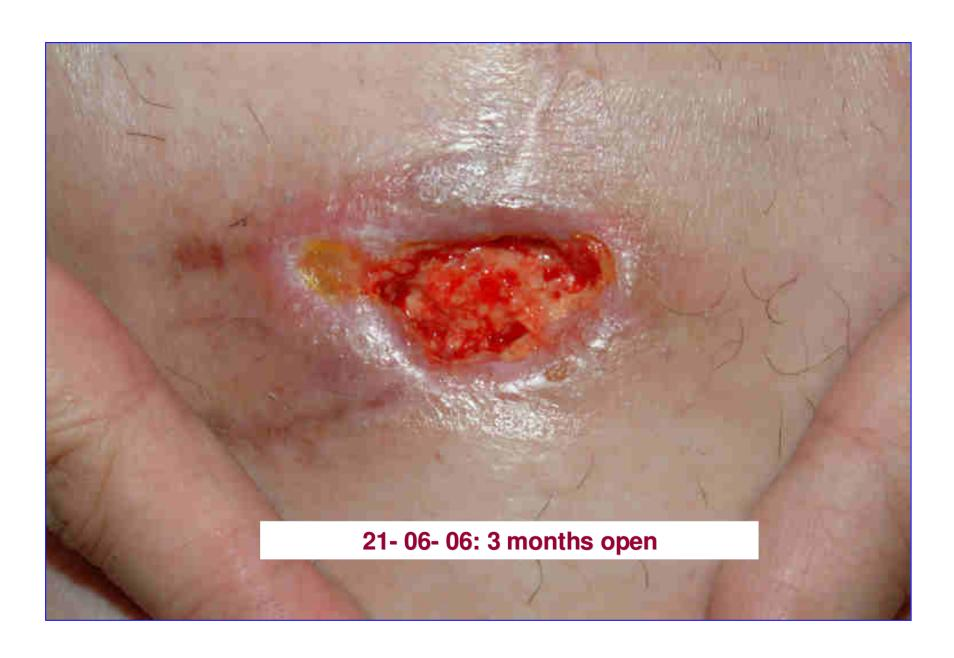

**Dept of Plastic & Reconstructive Surgery / UZGent** 





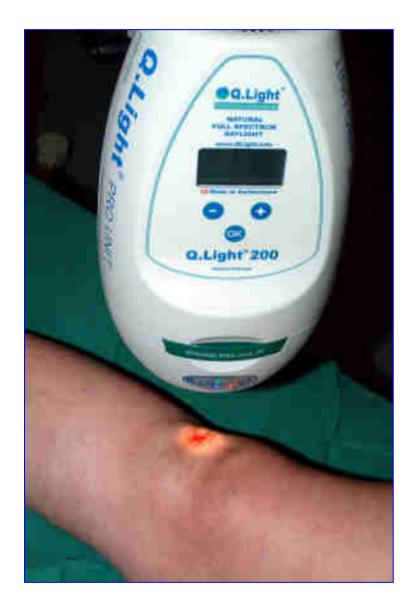

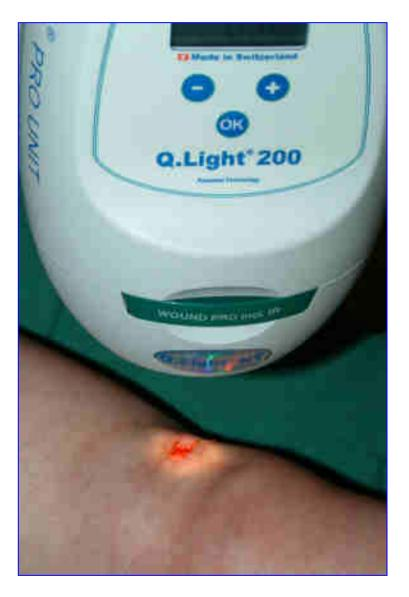

**Dept of Plastic & Reconstructive Surgery / UZGent** 





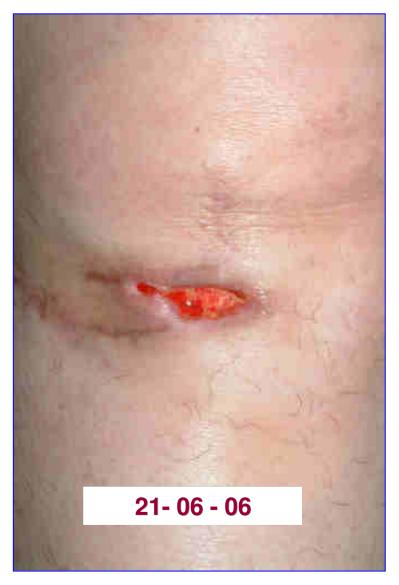

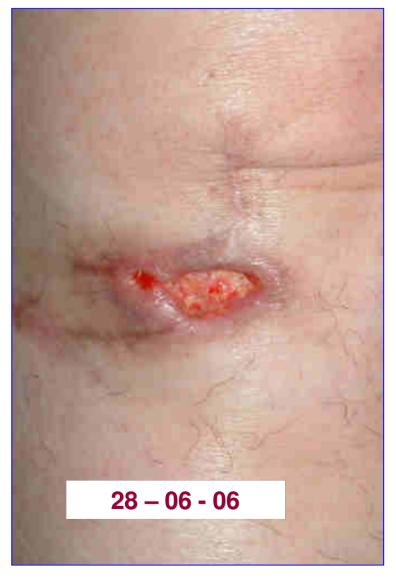

**Dept of Plastic & Reconstructive Surgery / UZGent** 





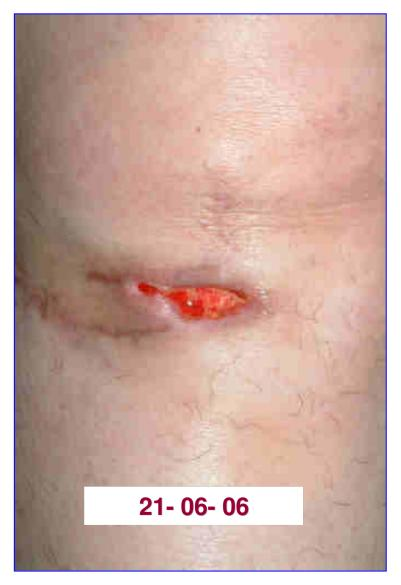

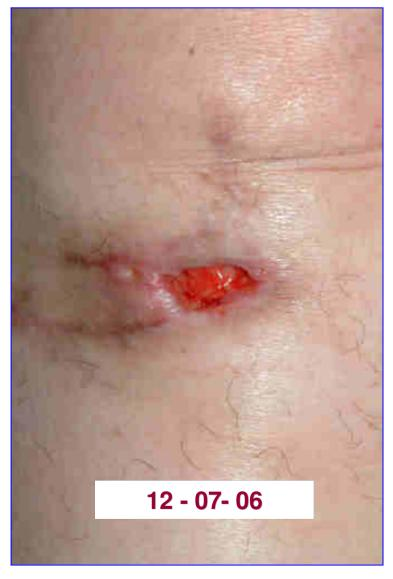

**Dept of Plastic & Reconstructive Surgery / UZGent** 





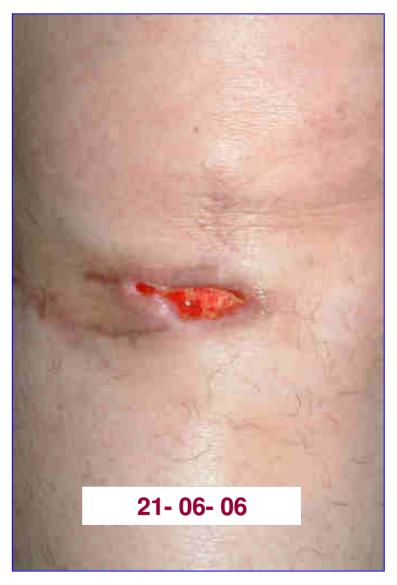

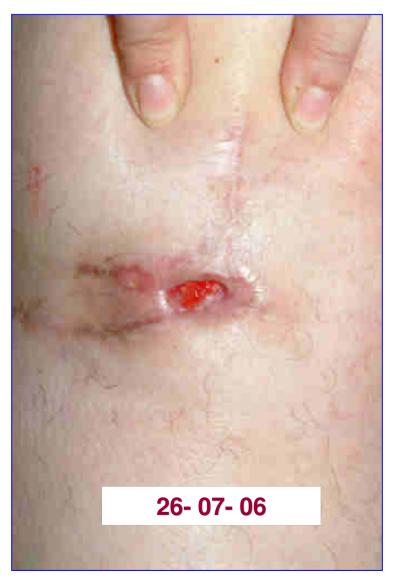

**Dept of Plastic & Reconstructive Surgery / UZGent** 





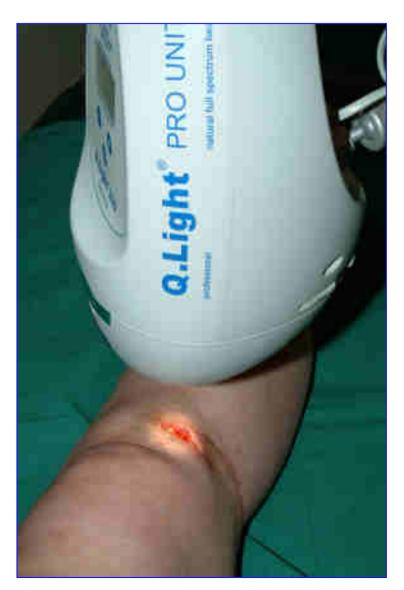

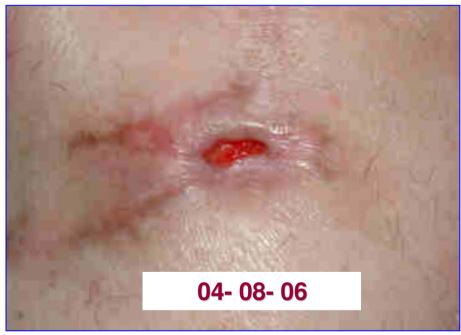

**Dept of Plastic & Reconstructive Surgery / UZGent** 





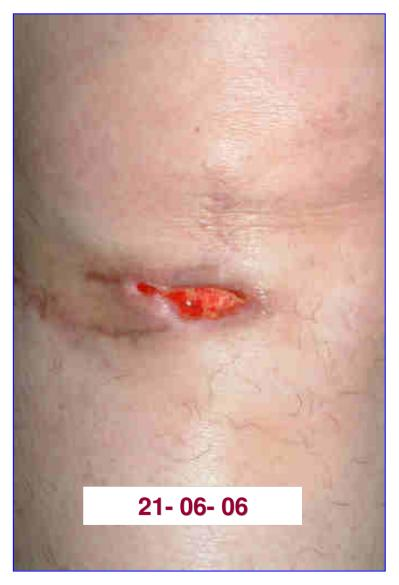

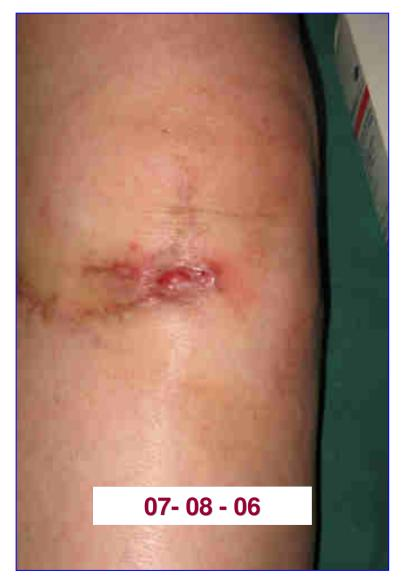

**Dept of Plastic & Reconstructive Surgery / UZGent** 





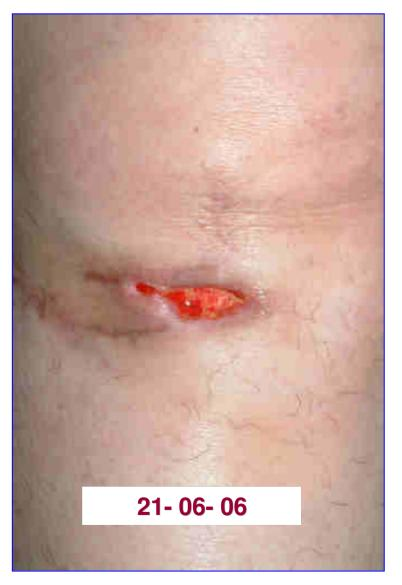

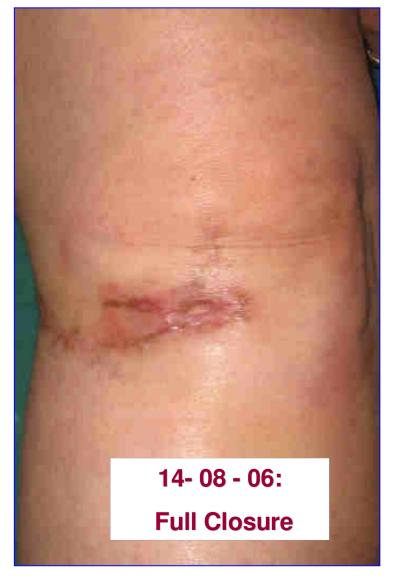

**Dept of Plastic & Reconstructive Surgery / UZGent** 





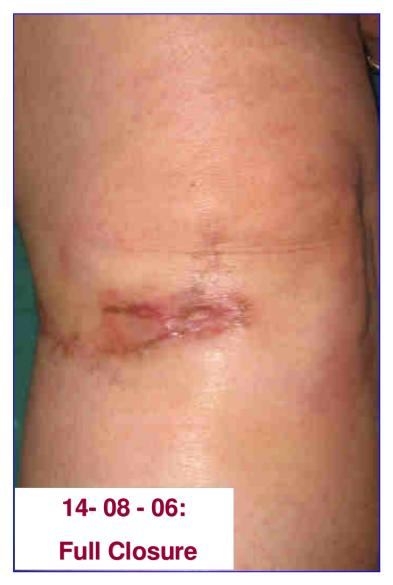

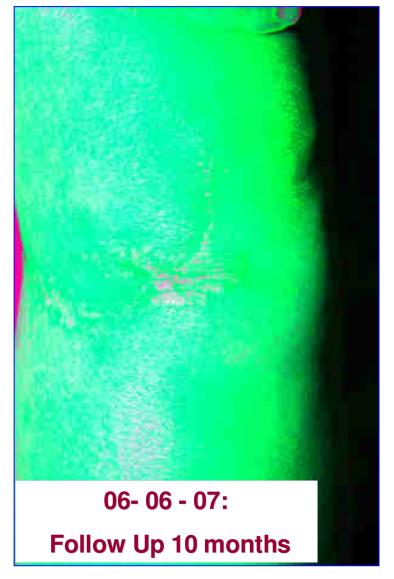

**Dept of Plastic & Reconstructive Surgery / UZGent**